De Anatomico Illustratione





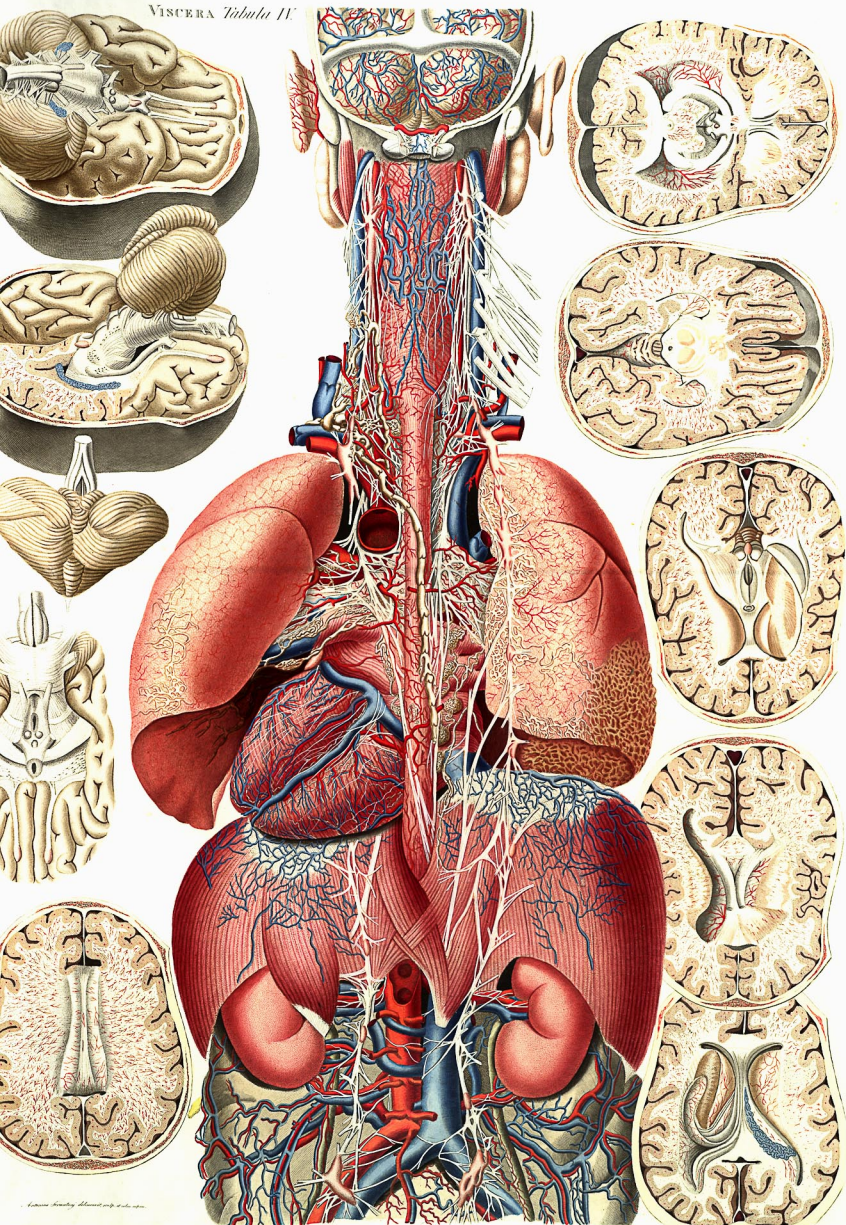

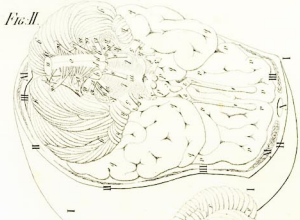

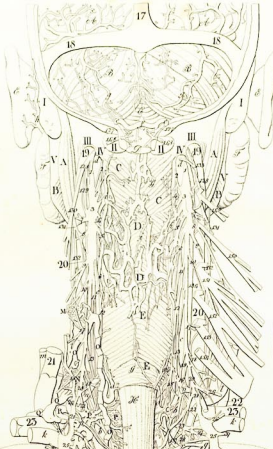

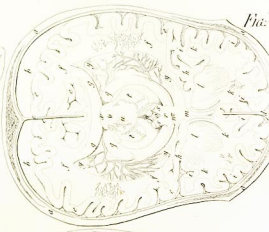

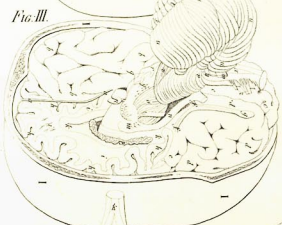

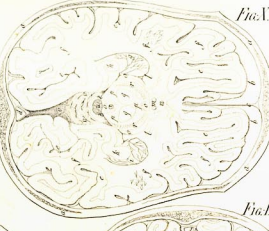

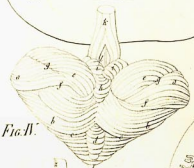

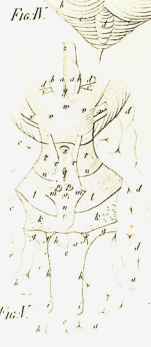

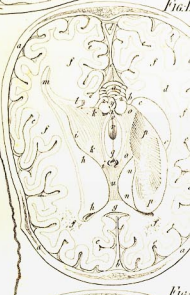

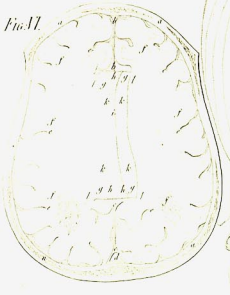

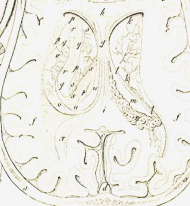

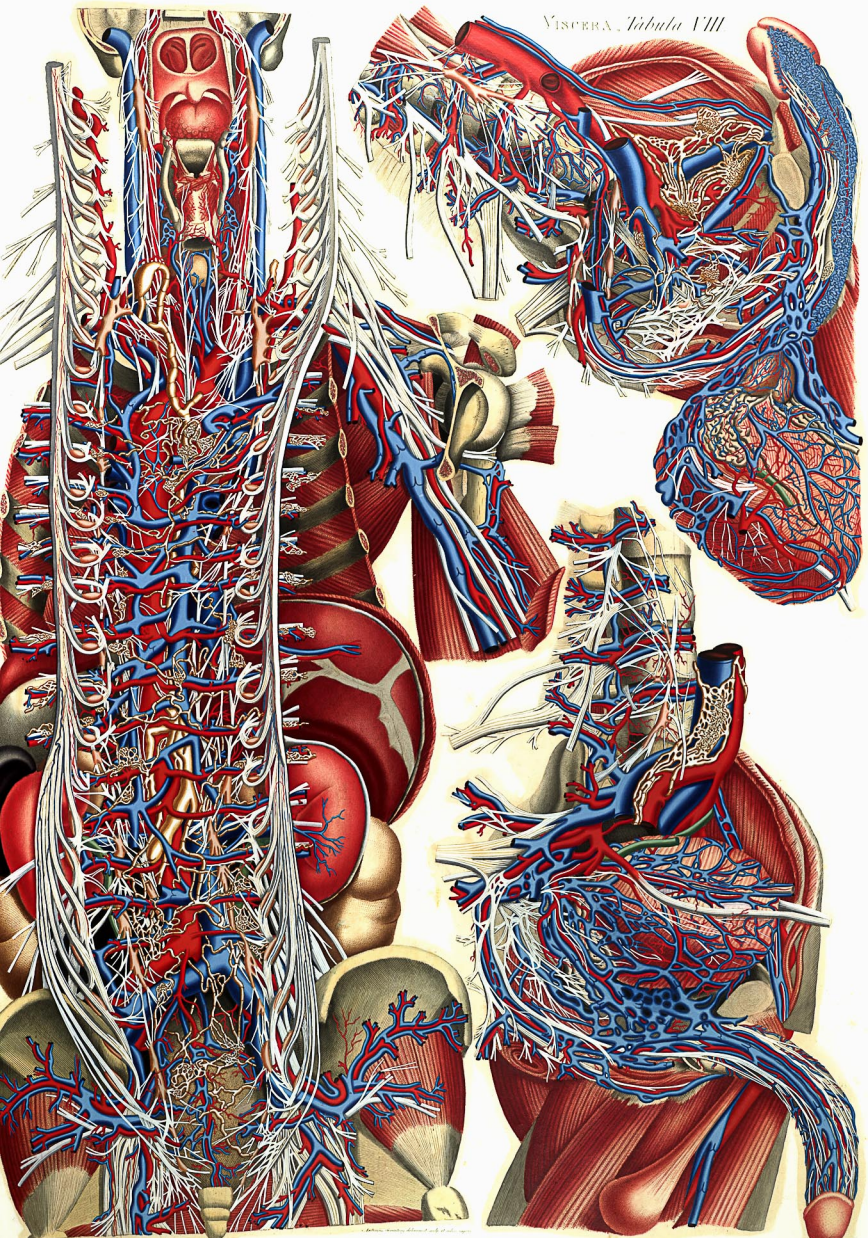

Fig. I.

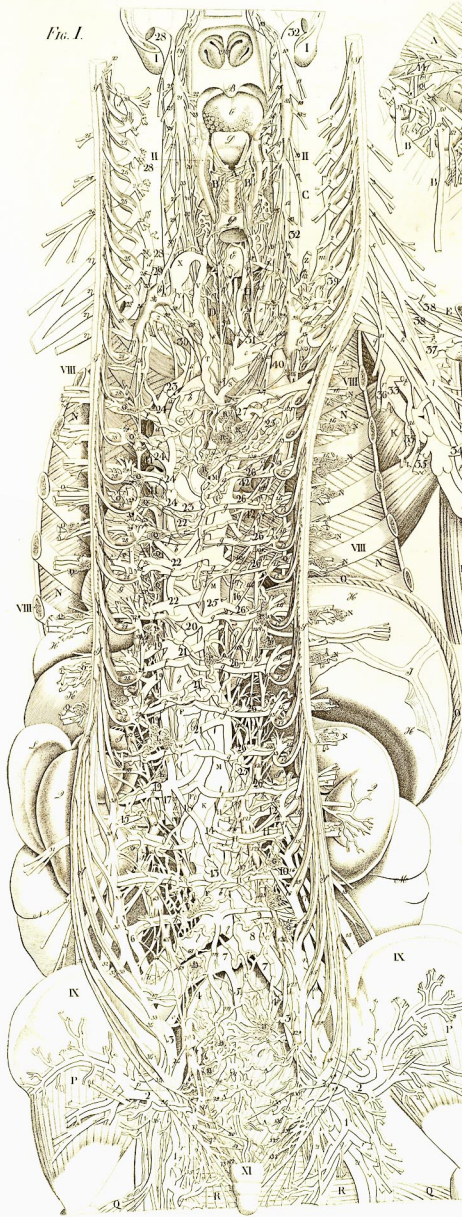

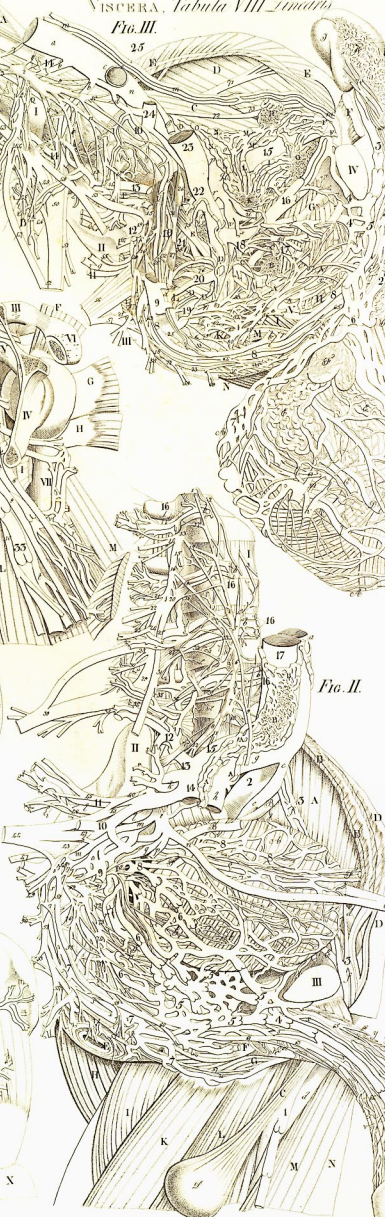

Fig. II.





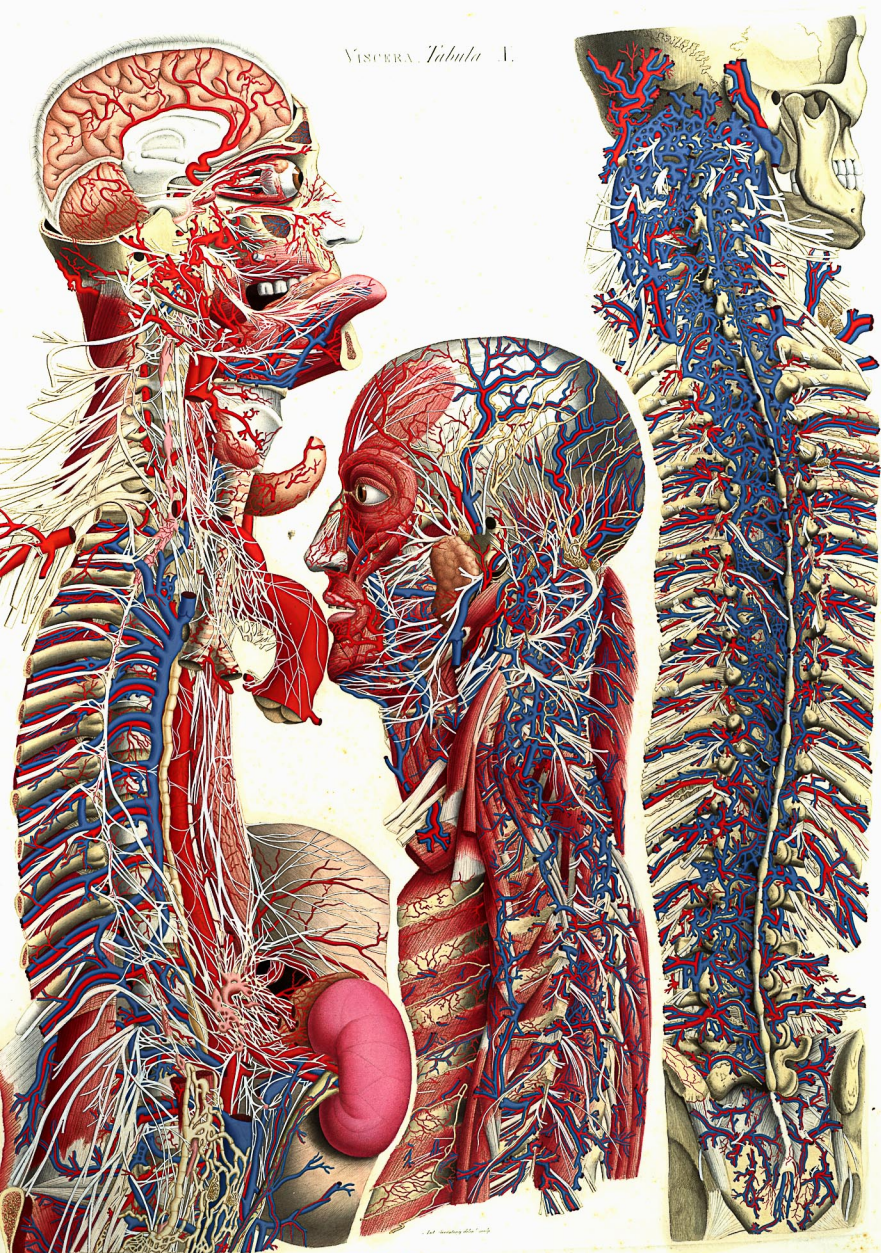

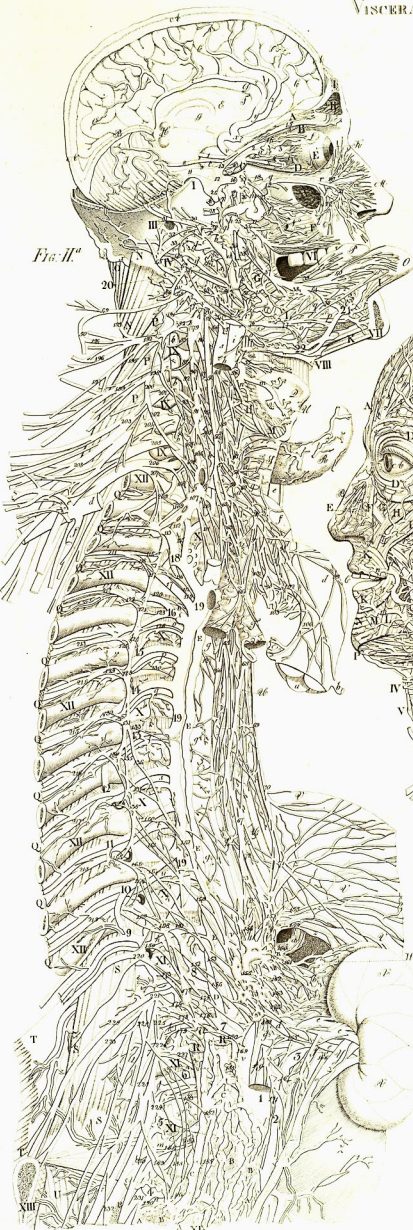

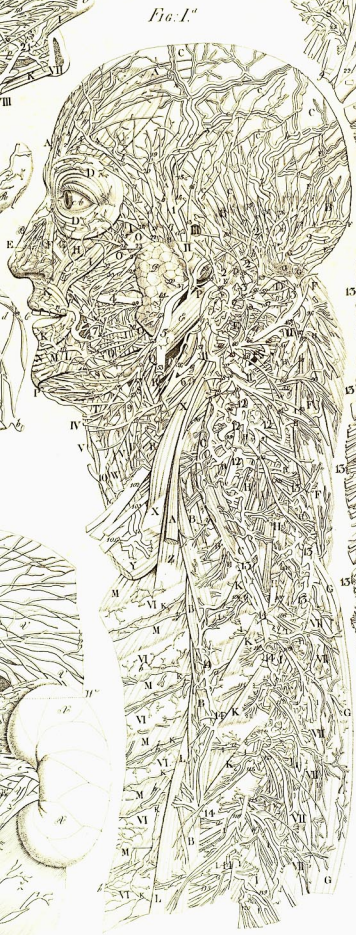

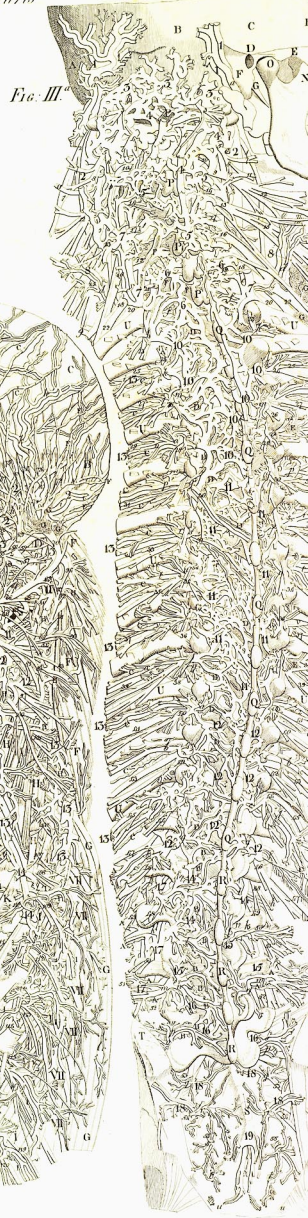

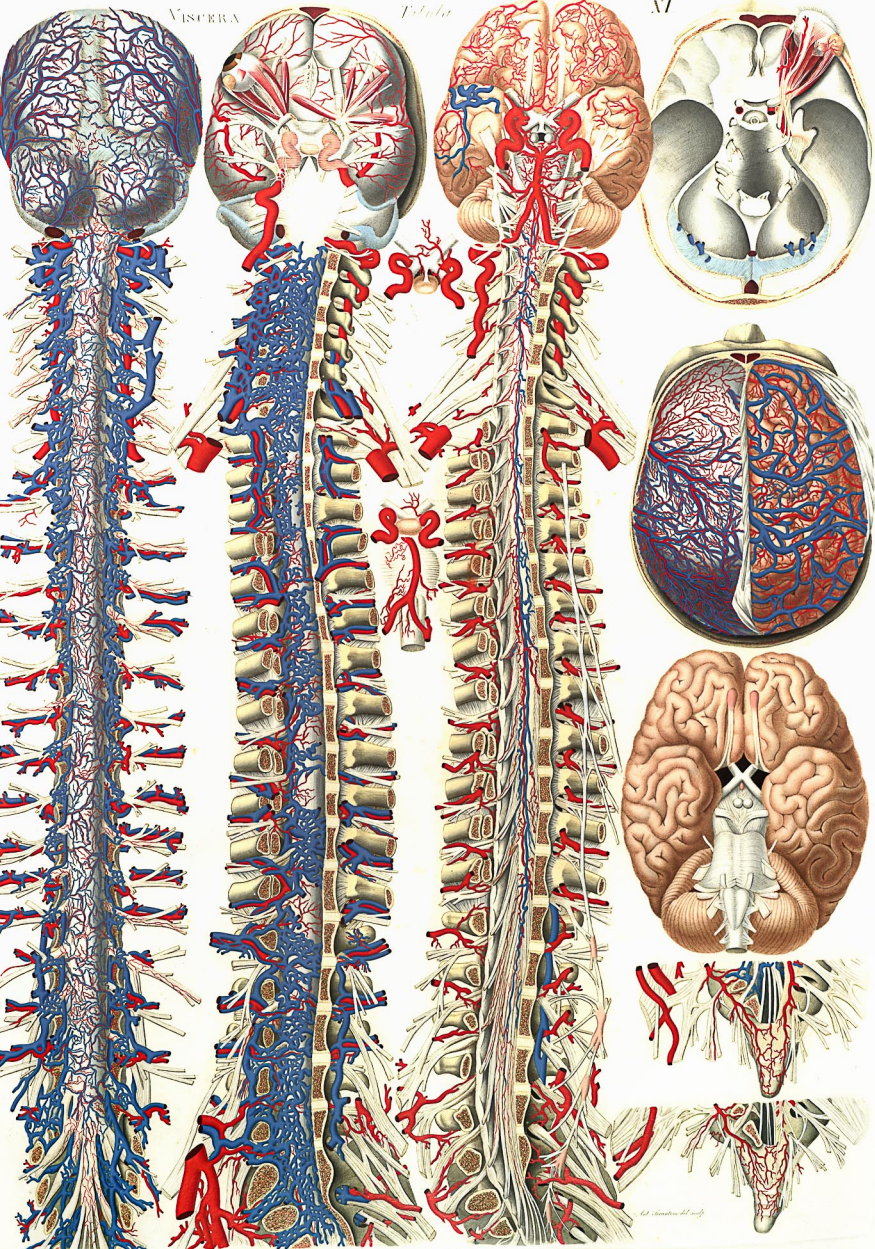

Fig. I

VISCERA

Fig. II

Tabula XI
Fig. III

Lincaris

Fig. VI

Fig. VII

Fig. IV

Fig. II. det.

Fig. III. det.



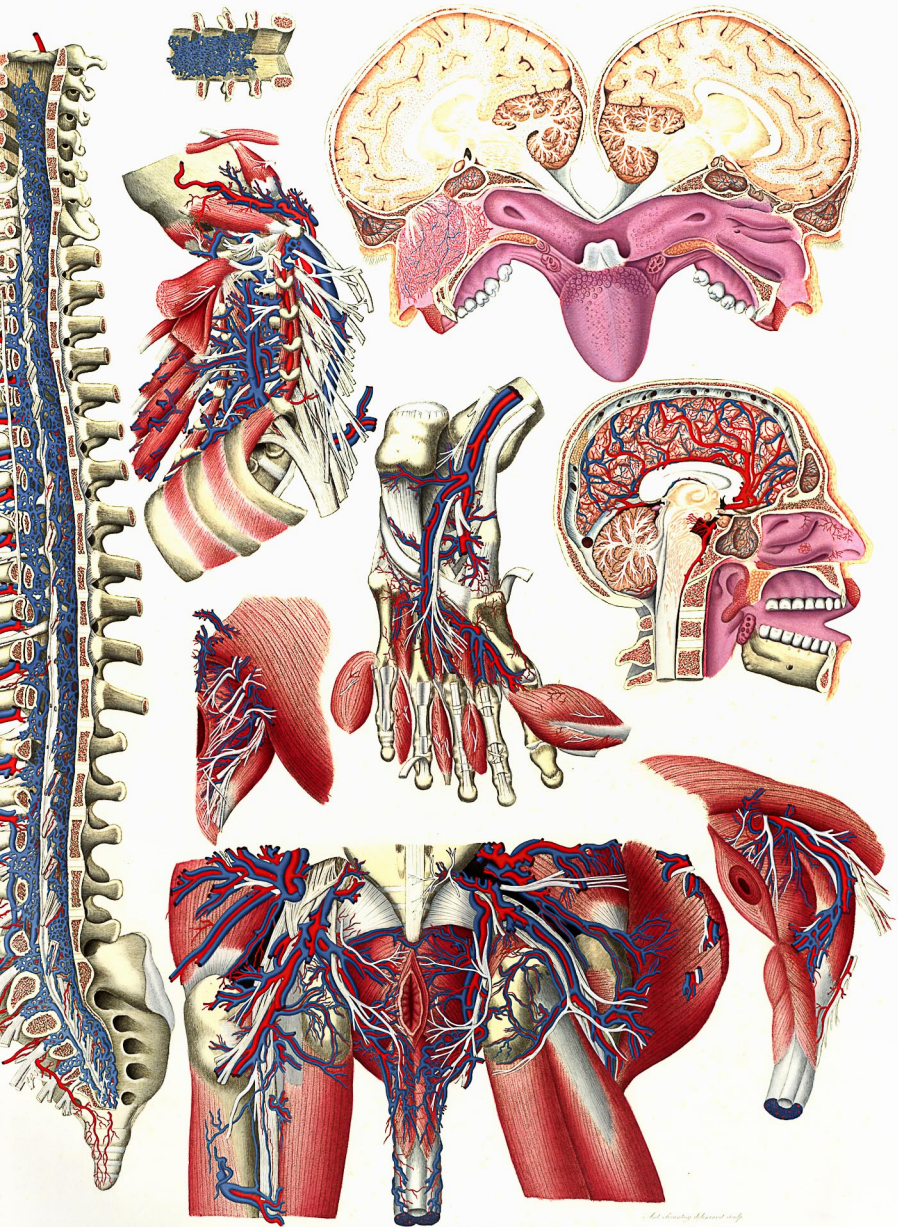

VISCERA Tabula XIV. Sincaris

Fig. I.

Fig. II.



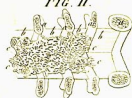

Fig. III.



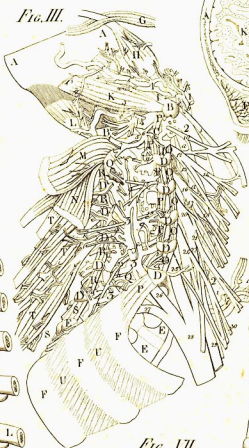

Fig. IV.

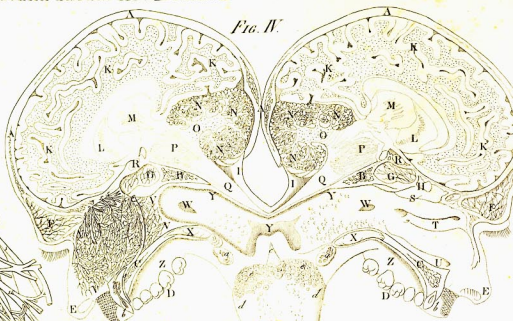

Fig. V.



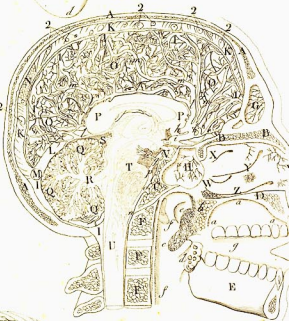

Fig. VI.



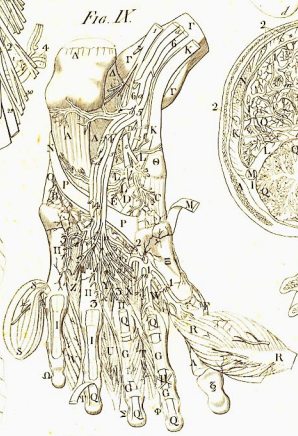

Fig. VII.



Fig. VIII.

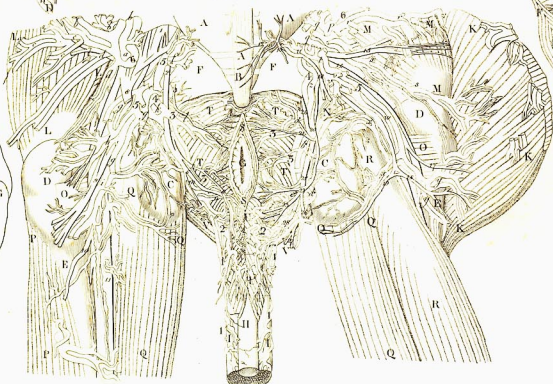

Fig. VIII.

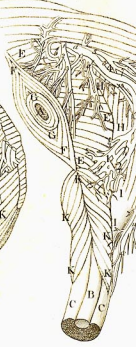

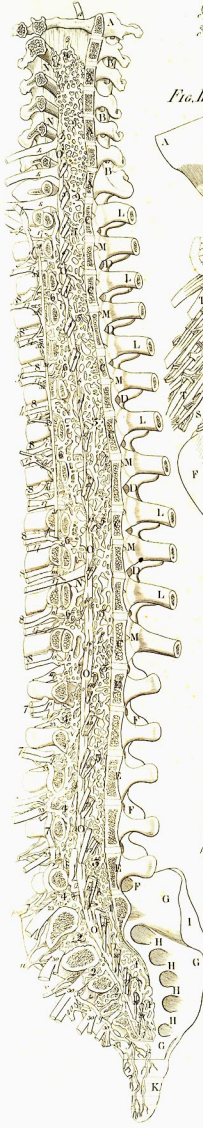

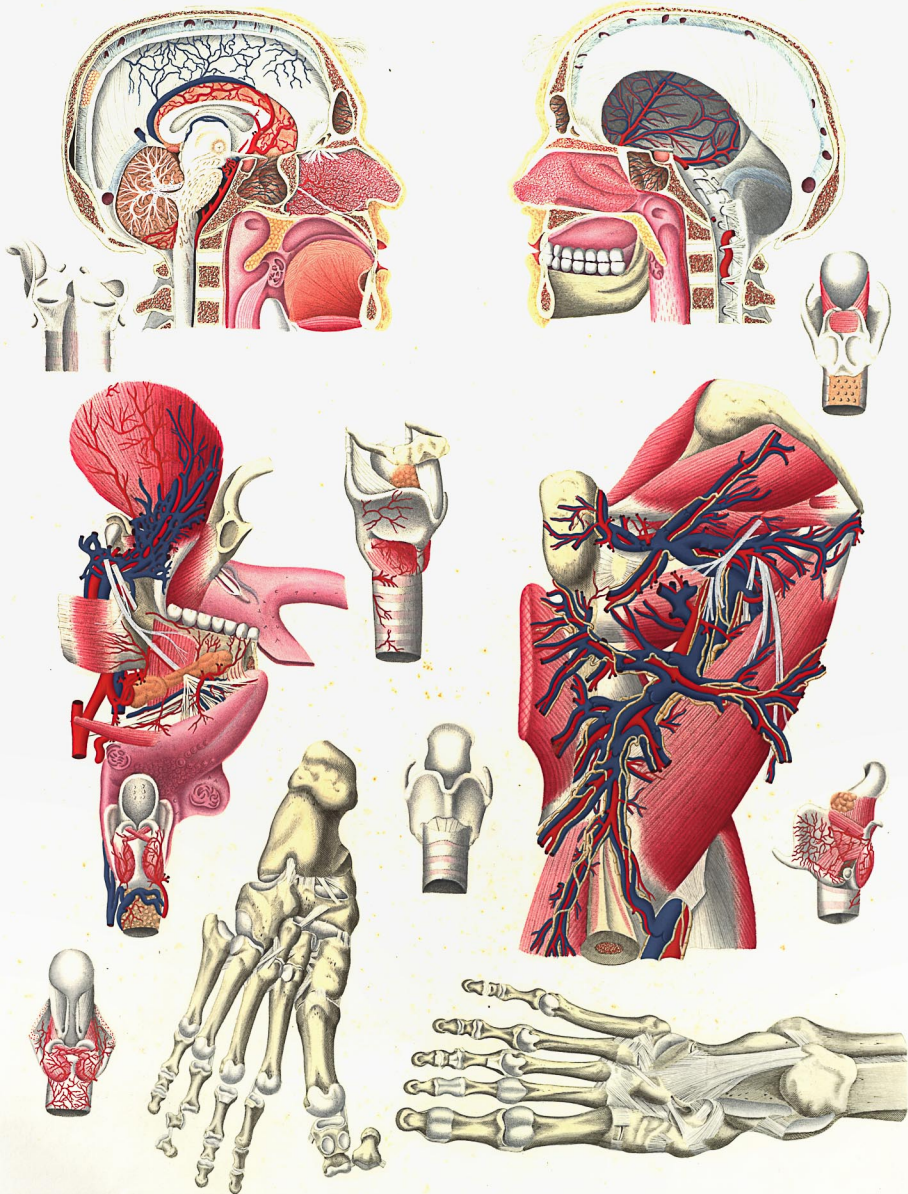

Fig. I.

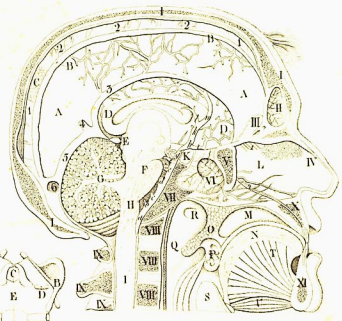

Fig. II.

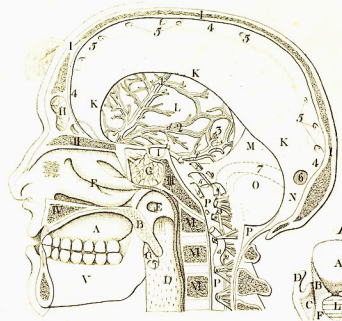

Fig. IV.



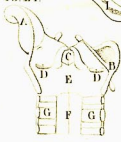

Fig. V.



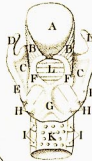

Fig. III.

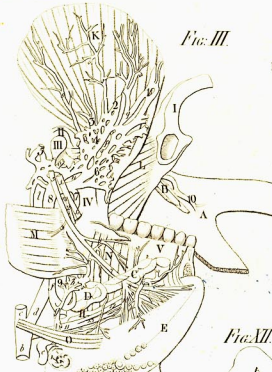

Fig. VI.

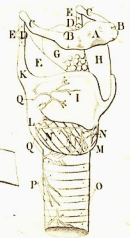

Fig. X.

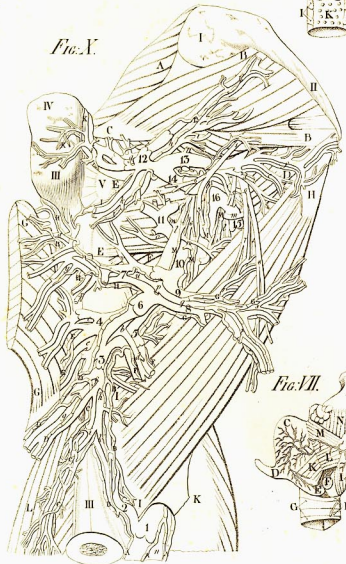

Fig. VII.



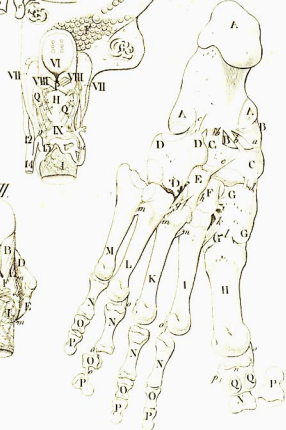

Fig. IV.



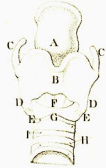

Fig. VIII.



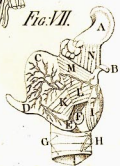

Fig. VIII.



Fig. VI.

